

pariétal



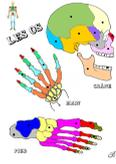

sphénoïde



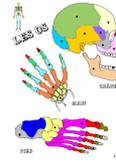

astragale



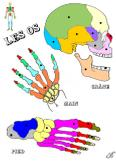

occipital



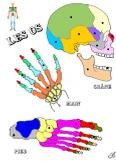

frontal



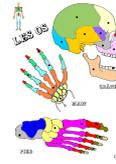

os du
métatarse



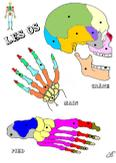

temporal



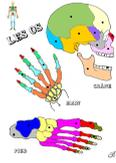

phalangine



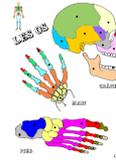

os du
métacarpe



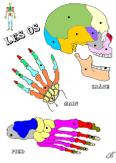

mandibule



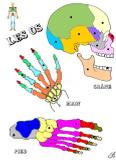

phalange



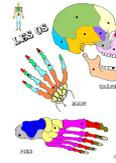

phalange



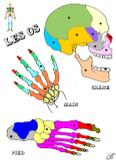

dents



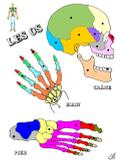

phalangette



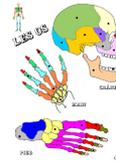

phalangine



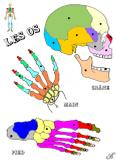

maxillaire



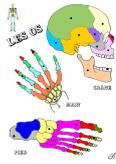

os du tarse



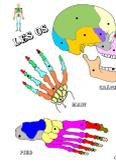

phalangette



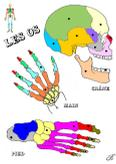

zygomatique



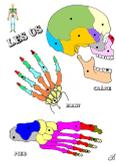

calcaneum



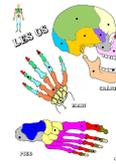

os du carpe



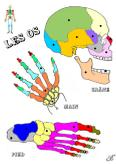

nasal



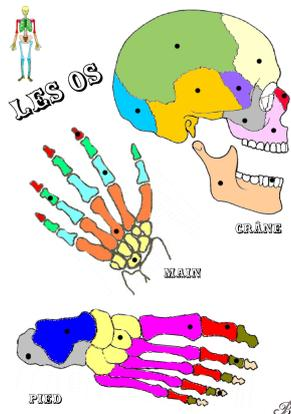

Les os



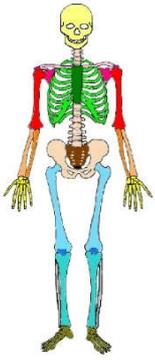

LES OS



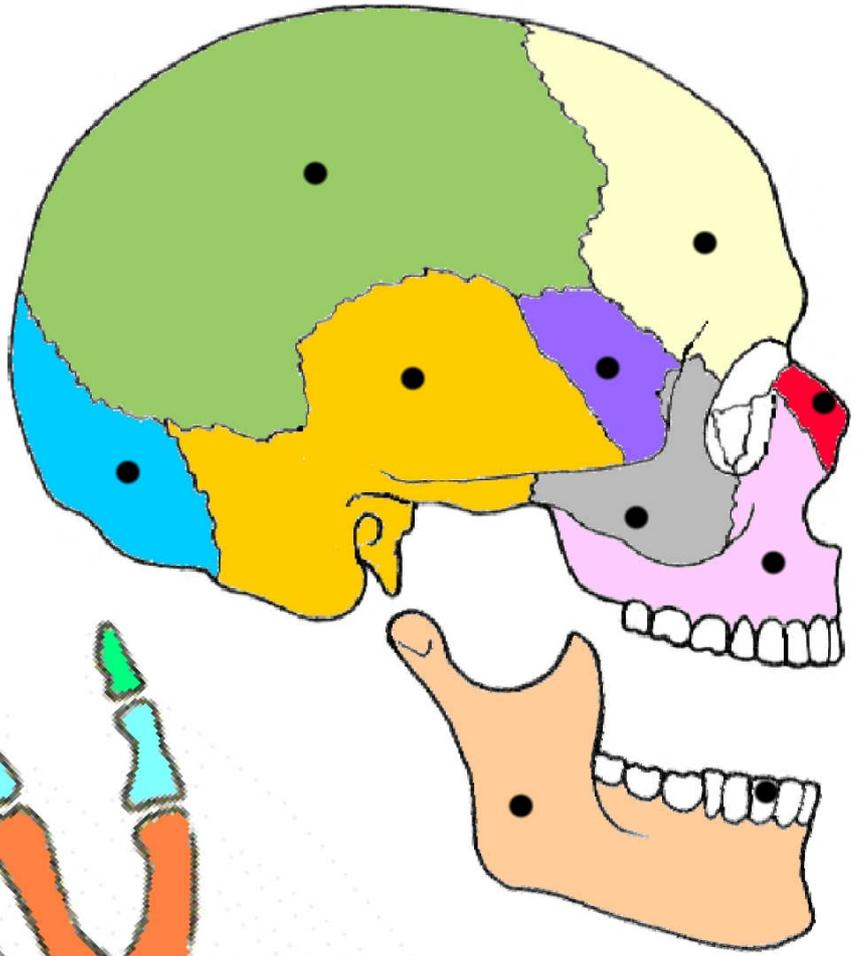

CRÂNE



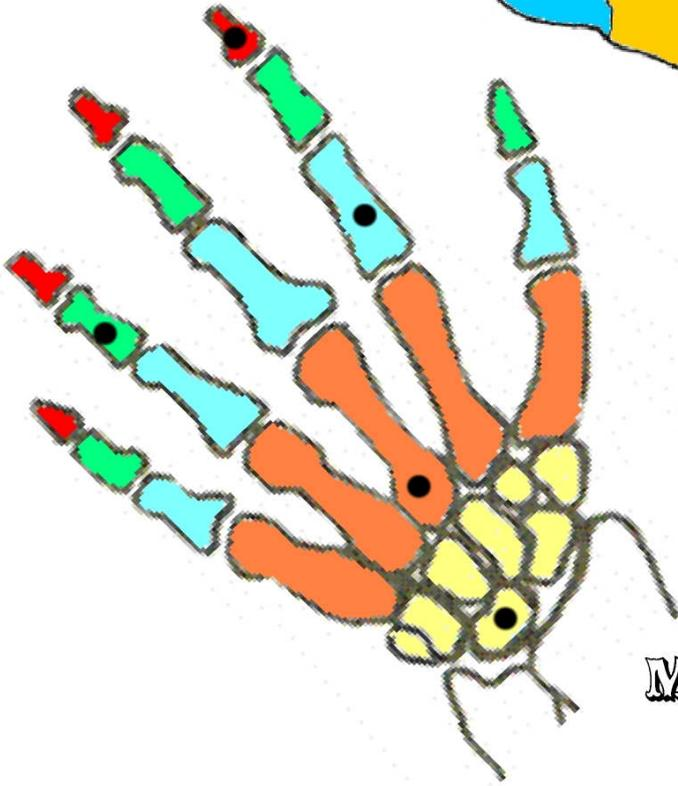

MAIN



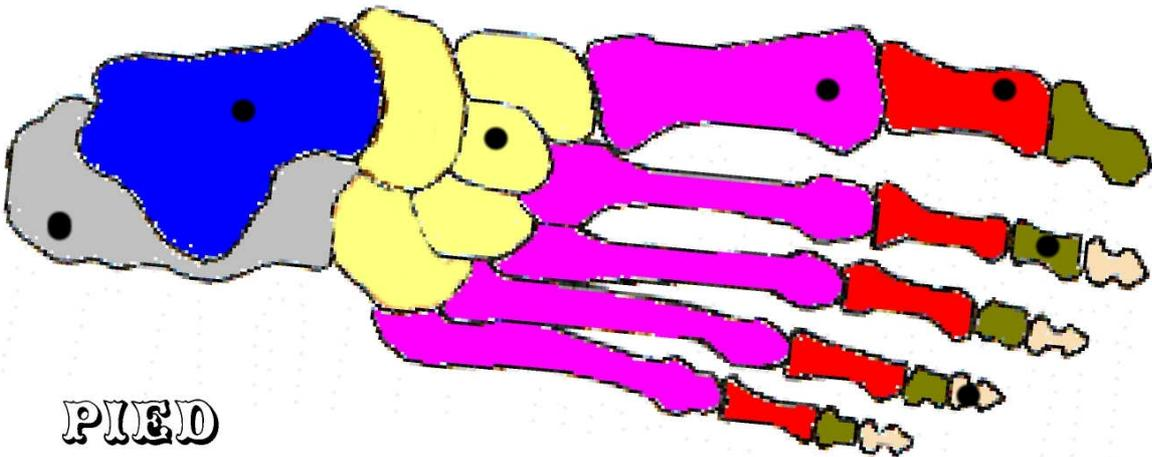

PIED



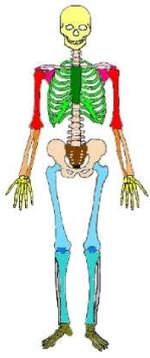

LES OS



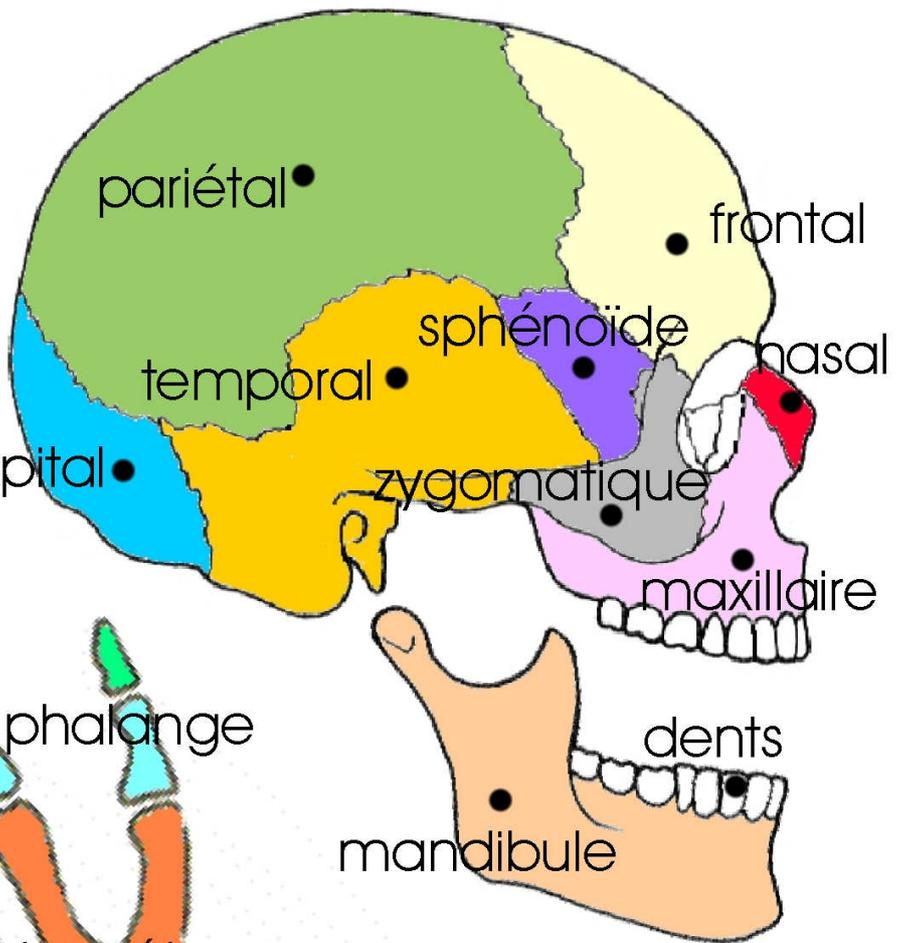

CRÂNE



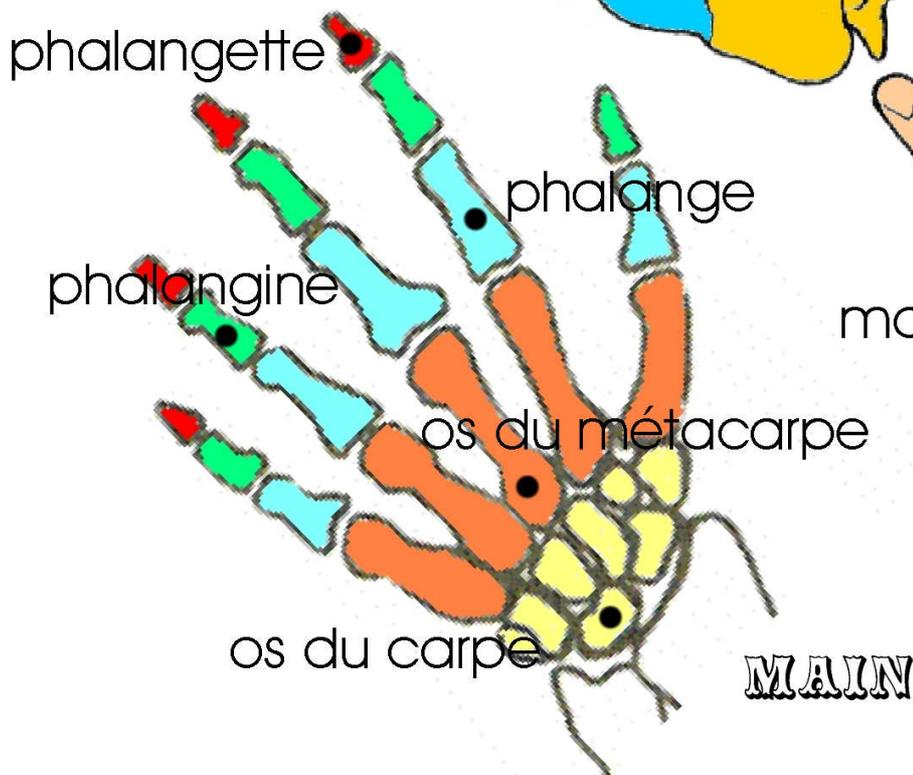

PIED

B